



The Indian
Orthopaedic
Research Group
presents



ISSN 2455-538X
Vol 7 | Issue 2
July-December 2021

Affiliated with Trauma Society of India

TRAUMA

INTERNATIONAL

Unique Journal of Trauma and Injury



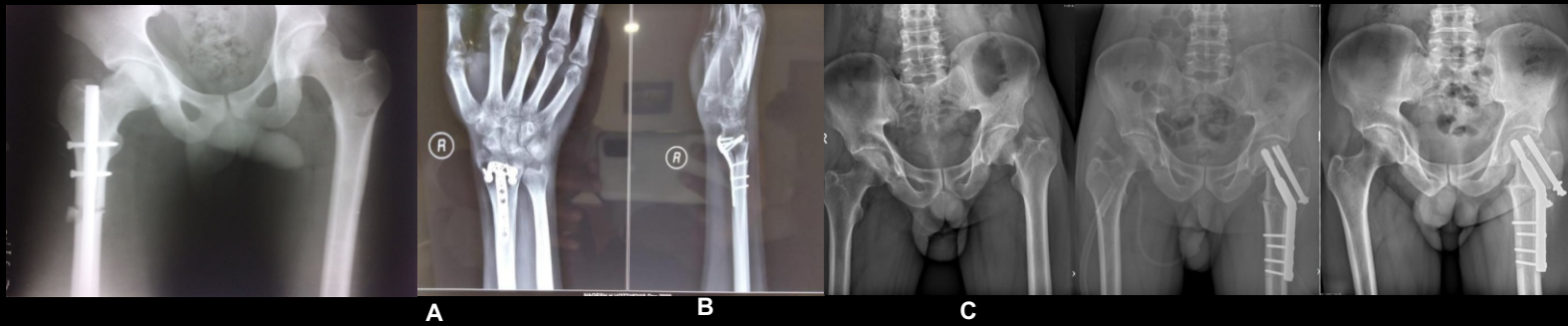

In This Issue

- Comparison of Functional Outcome Between Trans-2nd Metacarpal Fixation and Trans-Trapezium Fixation with K-Wire for Bennett Fracture
- Radiological Assessment and Functional Outcomes of Hand and Wrist in Patients with Distal End Radius Fractures
- Adult Traumatic Eight Days Old Anterior Dislocation of the Hip with Ipsilateral Fracture Upper Third Shaft Femur: An Atypical Case Report
- Volar Radiocarpal Subluxation an Unusual Complication Following Distal Radius Fracture Fixation with Locking Plate- A Case Report
- Sideswipe Injury to the Leg - A Hefty Price for an Autorickshaw Ride: A Case Report
- Management of Pauwels Type 3 Femur Neck Fracture by Open Reduction Internal Fixation with DHS System and Intertrochanteric Valgus Osteotomy: A Case Series

Indian Orthopaedic Research Group
Trauma Society of India

Trauma International is Index by Index Copernicus and Google Scholar



www.traumainternational.co.in